

SafeBlood Graft Procedure™

by SafeBlood Technologies

1-800-854-4855

Hx Present Illness/Past Medical Hx/Platelet Graft Therapy:

76 year old non-ambulatory male with a non-healing sacral wound that has been present for six months. Topical treatments proved ineffective. Wound continued to worsen over the following weeks. Patient had slight nutritional deficiency and significant weight loss.

Treatment Hx: Traditional wound care, surgical debridement of wounds.

Current Tx: Mesalt, Autologous platelet graft alternated with aquacel on non-graft weeks

Meds: Sinemet, Ibuprofen, Risperdal, Vit C, Vit E, Zinc, Bioxin

Autologous Platelet Graft: Applied on week 3,5,8

Week 1



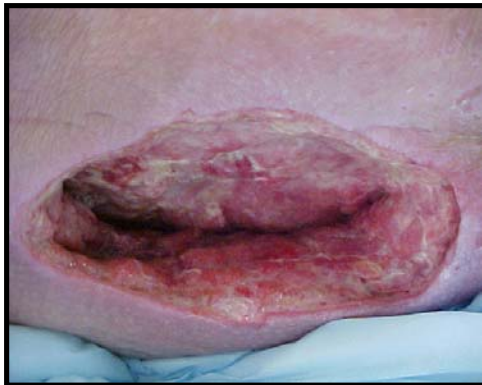

Week 6



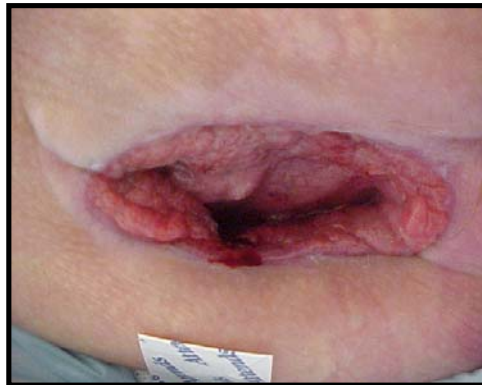

Week 15



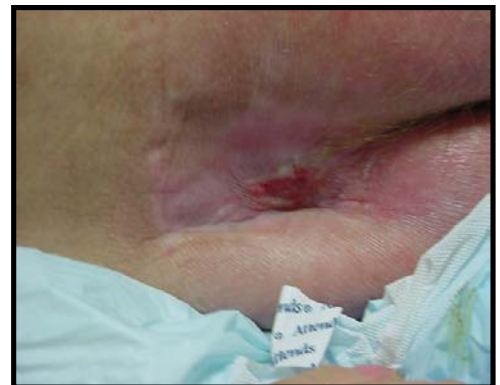

Wound Measurement Table

Volume (mm ³)	51100	46800	20400	10800	6144	0
Length (mm)	73	52	60	45	32	0
Width (mm)	25	45	20	20	20	0
Depth (mm)	28	20	17	12	8	0
Tunneling (mm)	43	15	15	15	6	0
Week #	1	3	6	8	10	15
Graft Performed		*	*	*		

