

SafeBlood Graft Procedure TM

BY SAFE BLOOD® TECHNOLOGIES

1-800-854-4855

Hx Present Illness/Past Medical Hx/Platelet Graft Therapy:

This ulcer on the right medial plantar arch area was present for 2 months. This was caused by wearing improper shoes. Past medical history was significant for Non-Insulin Dependent Diabetes Mellitus x 15 years, 20 year smoking history. Exam revealed normal pedal pulses. He was neuropathic.

He underwent the Autologous Platelet Grafting procedure on 8-6-01 and 9-10-01. The ulcer improved steadily and closed in January of 2002.



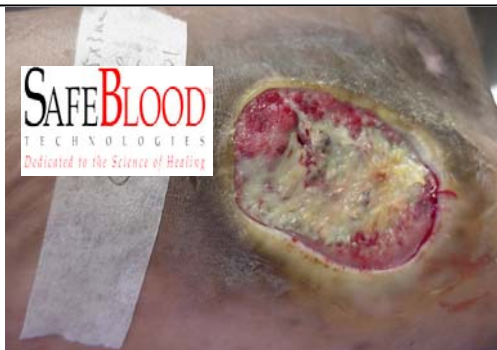

08-02-01



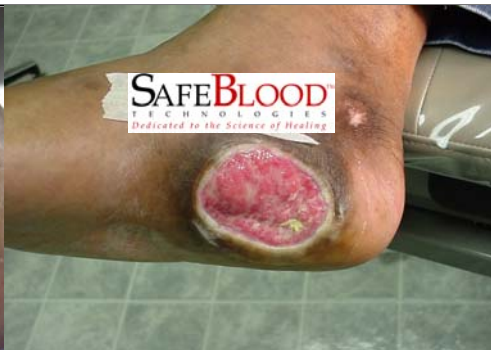

08-17-01



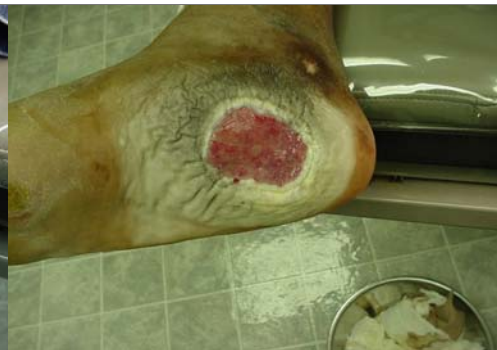

09-14-01



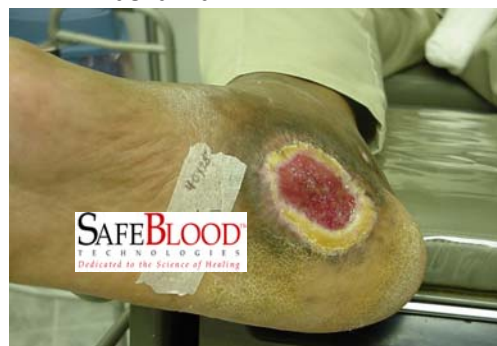

10-15-01



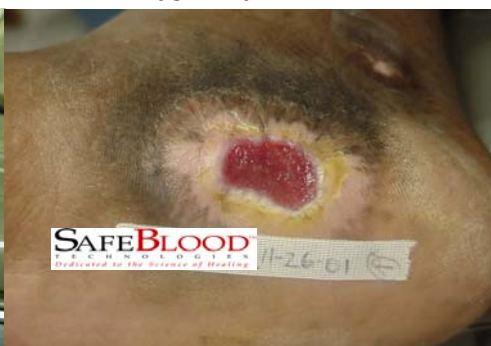

11-26-01



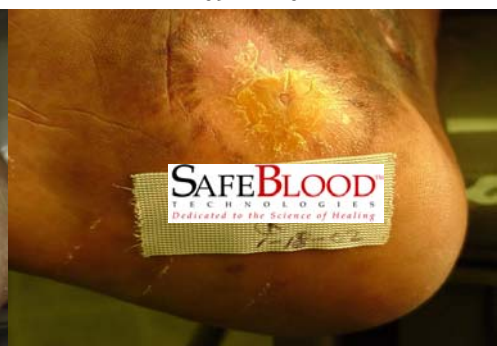

01-18-02

Wound Measurement Table

Volume (mm ³)	7425	1938	1247	589	299	0
Volume Reduction (%)	0%	74%	83%	92%	85%	100%
Length (mm)	55	51	43	19	13	0
Width (mm)	45	38	29	31	23	0
Depth (mm)	3	1	1	1	1	0
Date	8/2/01	9/4/01	10/1/01	11/12/01	12/7/01	1/18/02
Week #	1	5	9	15	19	24
Tissue graft performed?	*(8/6/01)*(9/10/01)					

