

SafeBlood Graft Procedure™

Using SafeBlood® Technologies

Hx Present Illness/Past Medical Hx/Platelet Graft Therapy:

42 y.o. female with long history of Diabetes. Presented with a Diabetic foot ulcer that abscessed up through the top of her foot. She was hospitalized prior to April 12 with treatment including surgical debridement, wet to dry dressings, and a **recommended amputation by 2 referring physicians**. Instead, the patient had an Autologous Platelet Graft and the wound has healed.



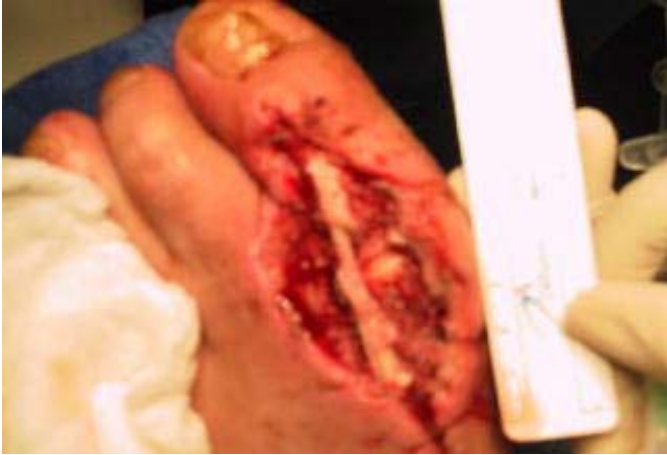

4/12/2001



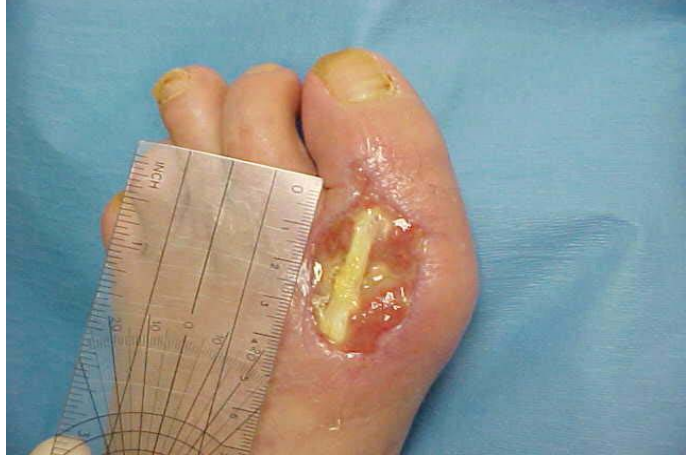

6/14/2001



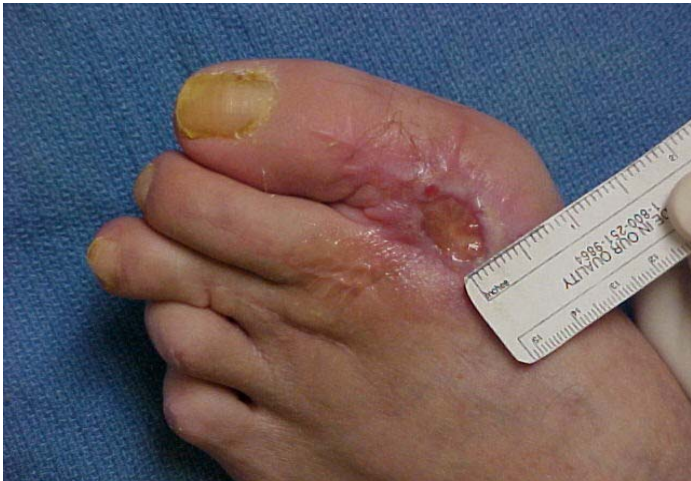

8/14/2001



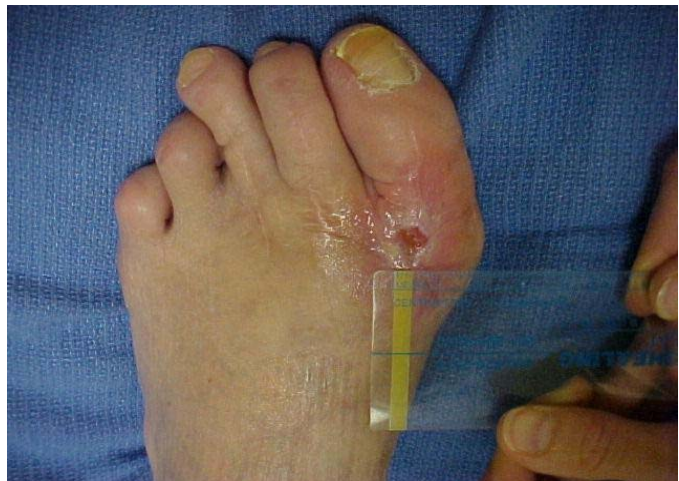

8/23/2001

Wound Measurement Table

Volume (mm ³)	1260	240	10
Volume Reduction (%)	0%	81%	94%
Length (mm)	7	4	1
Width (mm)	4.5	3	0.5
Depth (mm)	4	3	0.2
Date	4/12/01	6/14/01	8/23/01
Week #	1	8	18
Tissue graft performed?	*		

